

Thyroid metastases from colorectal cancer 14 years later: A case report and literature review

Metástasis tiroidea de un adenocarcinoma de colon 14 años después: informe de un caso y revisión de la bibliografía

Mikel Rojo-Abecia*, Daniel Rivera-Alonso, Sonia Herrero-Álvarez, Santiago Ochagavía-Cámara, and Antonio José Torres-García

Servicio de Cirugía General y del Aparato Digestivo, Hospital Clínico San Carlos, Madrid, España

Abstract

Metastases to the thyroid gland are unusual, especially from a colorectal cancer. We present the case of an 85-year-old female with a history of colon cancer in 2004 treated with surgery, who 14 years later develop dysphonia and dysphagia associated to an elevation of carcinoembryonic antigen. A pathologic thyroid mass was evidenced in a positron emission tomography-computed tomography. The colorectal origin of the mass was confirmed with a biopsy. The patient received surgical treatment doing the right hemithyroidectomy. This entity must be suspected in patients with oncological history and a new thyroid nodule. Surgery is a therapeutic option with either curative or palliative intent.

Keywords: Thyroid metastases. Colorectal cancer. Thyroidectomy.

Resumen

Las metástasis sobre el tiroides son inusuales y las de origen colorrectal son extremadamente infrecuentes. Se presenta el caso de una mujer de 85 años con antecedente de cáncer de colon intervenido en 2004 que 14 años después presenta signos clínicos de disfonía y disfagia relacionados con elevación del CEA. Tras realizarse una PET-TC se evidencia una masa tiroidea y se confirma su origen colorrectal mediante biopsia. La paciente se sometió a una hemitiroidectomía derecha. Esta entidad debe sospecharse en pacientes con antecedentes oncológicos y un nódulo tiroideo de nueva aparición. La intervención es una opción terapéutica con intención curativa y paliativa.

Palabras Clave: Metástasis tiroidea. Cáncer colorrectal. Tiroidectomía.

Introduction

Colorectal cancer is one of the most frequent cancers and the second in mortality¹. Approximately 20% of patients with colon cancer will present metastases at diagnosis and up to 50% will develop them

during the course of the disease, with the liver, lung, and peritoneal being the most common^{2,3}.

Metastases in the thyroid gland are unusual. They appear in 1.4-3% of patients whose initial suspicion was thyroid carcinoma⁴. However, studies of autopsies of subjects with disseminated neoplasms have found

Correspondence:

*Mikel Rojo-Abecia

Vallehermoso, 58, 3^oA

C.P. 28015, Madrid, España

E-mail: mrojoabecia@gmail.com

Date of reception: 23-02-2019

Date of acceptance: 17-04-2019

DOI: 10.24875/CIRUE.M19000204

Cir Cir (ENG). 2020;88(4):497-499

Contents available at PubMed

www.cirugiaycirujanos.com

2444-0507/© 2019 Academia Mexicana de Cirugía. Published by Permanyer. This is an open access article under the CC BY-NC-ND license (<http://creativecommons.org/licenses/by-nc-nd/4.0/>).

between 2 and 24% of metastases on this gland^{5,6}. The origin of the primary tumor is usually the lung, kidney, or breast depending on the series⁷⁻⁹. Metastases of colorectal cancer on the thyroid are extremely rare and are usually diagnosed after several years of follow-up⁴.

Clinical case

We present the case of an 85-year-old female patient who underwent a right hemicolectomy in 2004 for a T3N0M0 cecum adenocarcinoma and who presented pulmonary metastases of the tumor up to 3 times during the following 5 years, requiring segmental resections and adjuvant treatment with oxaliplatin and capecitabine. Subsequent follow-up was carried out without incident until 14 years later when an elevation of the carcinoembryonic antigen was detected in an analytical control. At this time, the patient had begun to develop dysphonia and dysphagia. A positron emission tomography-computed tomography (PET-CT) was performed (Fig. 1), evidencing pathological uptake at the thyroid level and the study was completed with an ultrasound-guided fine-needle aspiration, observing a 3 cm nodule with irregular edges being biopsied with a cytopathological diagnosis of Bethesda VI, compatible with large bowel metastasis. The immunohistochemical study showed positivity for CDX2 and CK20 and negativity for CK7.

Surgical treatment was carried out, evidencing important infiltration of pre-thyroid muscles, trachea, and cricoid cartilage by the tumor located in the right thyroid lobe. Due to this, it was decided to perform the right hemithyroidectomy to alleviate the patient's symptoms. The patient went through the post-operative period without incident and was discharged with good progress. The definitive pathological anatomy confirmed that it was a metastasis from adenocarcinoma of intestinal origin with positive staining for CDX2 and CK20 (Fig. 2).

Discussion

The first reference in literature of a metastasis in the thyroid gland is attributed to Virchow, who described a metastasis of a testicular tumor in 1871. Despite being a highly vascularized organ, the incidence of metastasis to the thyroid is low. The causes of this phenomenon are not clearly defined, but classically, the speed of blood flow and the high

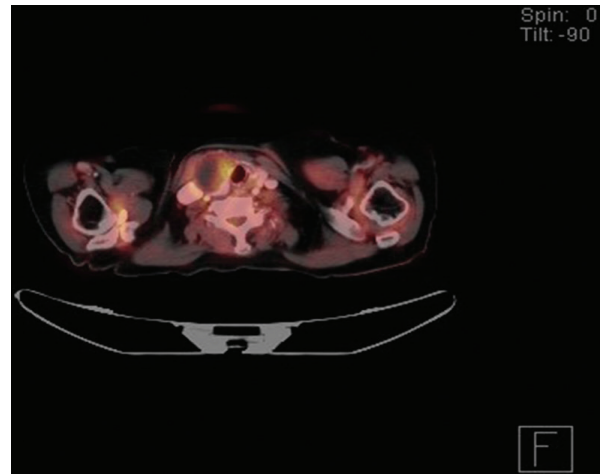

Figure 1. Positron emission tomography-computed tomography showing the pathological uptake in the thyroid gland.

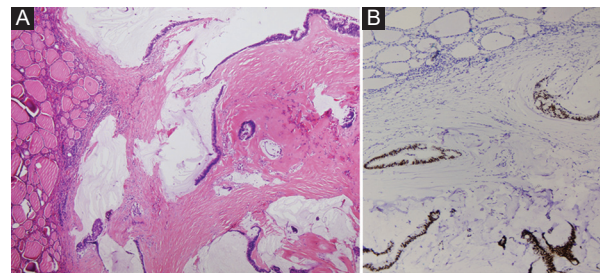

Figure 2: A: Normal thyroid architecture is widely dispersed by the presence of metastatic intestinal glands and interstitial mucin lakes (H-E $\times 40$). B: Nuclear staining for CDX2 immunomarker confirms their colorectal origin.

concentration of iodine and oxygen in the thyroid parenchyma are proposed⁷. In fact, thyroid disorders that reduce blood supply or iodine levels such as Hashimoto's thyroiditis have been proposed as risk factors for thyroid metastases¹⁰.

The series with the highest number of cases of thyroid metastases from colorectal cancer show a similar proportion of involvement in men and women. The most frequent location of the primary tumor is the left colon or rectum and most patients present or have presented other distant metastases being the most frequent pulmonary metastases.

In some cases, this pattern of dissemination of the disease is not associated with liver metastasis, a fact that can be explained by hematogenous extension through the vertebral venous system avoiding the portal system¹¹. This system was described by Breschet, in 1919, and is a venous plexus lacking valves, which connects the pelvis with the systemic circulation and the central nervous system. In 1940, Batson gave it clinical significance by relating it to the bone spread of prostate cancer.

The clinical presentation is variable. Many patients are asymptomatic and the diagnosis is obtained during the follow-up. If there are symptoms, a palpable cervical mass is the most frequent and may be associated with dysphagia, dysphonia, or dyspnea as in the case of our patient¹².

The elevation of tumor markers can be an early diagnostic sign. Imaging tests such as CT, ultrasound, or PET scan may be useful, but fine-needle aspiration is the test of choice to differentiate a primary thyroid nodule from a metastasis⁶. Immunohistochemistry of primary thyroid tumors is positive for CK7 and negative for CK20, while in metastases of colorectal origin, like our patient, it is positive for CK20 and negative for CK7.

Treatment options are not clearly defined. There is not enough evidence on the extent of surgical resection. In bilateral disease, total thyroidectomy is recommended. If the disease affects only one of the lobes, most authors recommend lobectomy to minimize the risk of recurrent laryngeal nerve or parathyroid injury⁶; however, others defend total thyroidectomy based on the high probability of multicentric disease¹³. Local resection would be indicated in those patients, in whom only symptomatic palliation can be offered.

Lymph node involvement is rare, so prophylactic lymphadenectomy is not recommended⁶. The penetration of chemotherapy is low in the thyroid gland; however, recent studies show benefit when combining different agents. Finally, the role of radiotherapy is mainly the palliative treatment of symptoms in patients with unresectable disease or who would not support surgery¹⁴.

The prognosis of these patients is generally unfavorable. Survival is determined by the degree of malignancy of the primary tumor and by the presence or absence of metastasis in other locations. Surgical treatment with R0 resection of thyroid disease seems to be able to increase survival if there are no other metastases¹¹.

Conclusion

The metastasis of colorectal adenocarcinoma in the thyroid gland is a rare entity, but it should be part of our differential diagnosis in patients with new appearance thyroid nodule with a previous oncological history. Although there is no established standard treatment, surgical resection has proven to be a valid option for the management of this disease, either with curative intent or for the palliation of local symptoms.

Acknowledgments

The authors would like to thank the section of Endocrine Surgery of the Hospital Clínico San Carlos, operating room nurses, and pathology service.

Conflicts of interest

The authors declare not having any conflicts of interest.

Ethical disclosures

Protection of human and animal subjects. The authors declare that no experiments were performed on humans or animals for this study.

Confidentiality of data. The authors declare that they have followed the protocols of their work center on the publication of patient data.

Right to privacy and informed consent. The authors have obtained the written informed consent of the patients or subjects mentioned in the article. The corresponding author is in possession of this document.

References

1. Corral J, Castells X, Molins E, Chiarello P, Borrás JM, Cots F, et al. Long-term costs of colorectal cancer treatment in Spain. *BMC Health Serv Res.* 2016;16:56.
2. Riihimäki M, Hemminki A, Sundquist J, Hemminki K. Patterns of metastasis in colon and rectal cancer. *Sci Rep.* 2016;6:29765.
3. Kindler HL, Shulman KL. Metastatic colorectal cancer. *Curr Treat Opt Oncol.* 2001;2:459-71.
4. Nicosia L, Alessi S, Proh M, Grosso E, Ansarin M, Vingiani A, et al. Solitary thyroid metastasis from colon cancer: a rare case report. *Ecan-cermedicalsience.* 2016;10:696.
5. Wood K, Vini L, Harmer C. Metastases to the thyroid gland: the royal Marsden experience. *Eur J Surg Oncol.* 2004;30:583-8.
6. Nixon IJ, Coca-Pelaz A, Kaleva AI, Triantafyllou A, Angelos P, Owen RP, et al. Metastasis to the thyroid gland: a critical review. *Ann Surg Oncol.* 2017;24:1533-9.
7. Willis RA. Metastatic tumours in the thyroid gland. *Am J Pathol.* 1931;7:187-208.3.
8. Kim TY, Kim WB, Gong G, Hong SJ, Shong YK. Metastasis to the thyroid diagnosed by fine-needle aspiration biopsy. *Clin Endocrinol (Oxf).* 2005;62:236-41.
9. Shimaoka K, Sokal JE, Pickren JW. Metastatic neoplasms in the thyroid gland. Pathological and clinical findings. *Cancer* 1962;15:557-65.
10. Straccia P, Mosseri C, Brunelli C, Rossi ED, Lombardi CP, Pontecorvi A, et al. Diagnosis and treatment of metastases to the thyroid gland: a meta-analysis. *Endocr Pathol.* 2017;28:112-20.
11. Keranmu A, Zheng H, Wu Y, Zhao J, Xu X, Liu F, et al. Comparative study of single-center patients with thyroid metastases from colorectal cancer and previously reported cases in the literature. *World J Surg Oncol.* 2017;15:88.
12. Lièvre A, Leboulleux S, Boige V, Travagli JP, Dromain C, Elias D, et al. Thyroid metastases from colorectal cancer: the institut gustave roussy experience. *Eur J Cancer.* 2006;42:1756-9.
13. Russell JO, Yan K, Burkey B, Scharpf J. Nonthyroid metastasis to the thyroid gland: case series and review with observations by primary pathology. *Otolaryngol Head Neck Surg.* 2016;155:961-8.
14. Coelho MI, Albano MN, Costa Almeida CE, Reis LS, Moreira N, Almeida CM, et al. Colon cancer metastasis to the thyroid gland: a case report. *Int J Surg Case Rep.* 2017;37:221-4.