

Treatment and outcome in 12 cases of olfactory neuroblastoma at Mexico's National Cancer Institute: A retrospective clinical analysis and literature review

Tratamiento y resultados en 12 casos de neuroblastoma olfatorio en el Instituto Nacional de Cancerología, México: análisis clínico retrospectivo y revisión de la literatura

José O. Navarro-Fernández¹, Juan L. Serrato-Avila², Mariana Hernández-Varela³,
M^a Fernanda Tejada-Pineda⁴, Rodrigo E. Hernández-Reséndiz⁵, Alejandro Monroy-Sosa¹,
Bernardo Cacho-Díaz¹, Ángel Herrera-Gómez⁶, and Gervith Reyes-Soto^{1*}

¹Department of Head and Neck, Unidad de Neurociencias, Instituto Nacional de Cancerología; ²Department of Neurosurgery, Centro Médico Nacional 20 de Noviembre, Instituto de Seguridad y Servicios Sociales de los Trabajadores del Estado; ³School of Medicine, Santiago Ramón y Cajal, Universidad Westhill; ⁴School of Medicine Ignacio Santos, Instituto Tecnológico de Estudios Superiores de Monterrey, Campus Ciudad de México; ⁵Hospital Central Sur de Alta Especialidad, Petróleos Mexicanos; ⁶Department of Oncological Surgery, Instituto Nacional de Cancerología, Ciudad de México, Mexico

Abstract

Introduction: Olfactory neuroblastoma (ONB) is a malignant neoplasm that arises from the upper nasal vault. **Objective:** We present a retrospective case series and clinical analysis of 12 ONB cases. **Materials and methods:** Patients with ONB treated at Mexico's National Cancer Institute between 2011 and 2018. **Results:** The Kadish proportion of B, C, and D stage was 16%, 58%, or 25%, respectively. Hyams Grade 1, 2, or 3 was 25%, 50%, and 25%, respectively. The most common surgical approach was the craniofacial in 5 cases (42%), followed by the transfacial in 4 cases (33%), and the endonasal endoscopic approach in 3 cases (25%). Gross total resection was achieved in 8 patients (67%). Five patients (42%) underwent a second operation due to recurrent/progressive disease. The surgical complication rate was 8.3%. Progression-free survival was 41 months and the mean overall survival was 63.6 months. **Conclusions:** Surgical resection followed by radiotherapy, and chemotherapy for metastatic and recurrent disease provides the best outcome in terms of survival and recurrence. To the best of our knowledge, this is the first series of cases reported in Mexico.

Keywords: Olfactory neuroblastoma. Kadish. Hyams. Skull base. Craniofacial approach. Endoscopic endonasal approach.

Resumen

Antecedentes: El neuroblastoma olfatorio es una neoplasia maligna que se origina en la bóveda nasal superior. **Objetivo:** Presentar una serie de casos y un análisis clínico retrospectivo. **Método:** Pacientes con neuroblastoma olfatorio tratados en el Instituto Nacional de Cancerología, de México, entre 2011 y 2018. **Resultados:** La proporción de Kadish en las etapas B, C y D fue del 16, el 58 y el 25%, respectivamente. Los grados 1, 2 y 3 de Hyams fueron el 25, el 50 y el 25%, respectivamente. El abordaje quirúrgico más frecuente fue el craneofacial, en cinco casos (42%), seguido del transfacial en

Correspondence:

*Gervith Reyes-Soto

Avda. San Fernando, 22

Col. Sección XVI, Del. Tlalpan

C.P. 14080, Ciudad de México, México

E-mail: gervith_rs@hotmail.com

Date of reception: 13-02-2019

Date of acceptance: 17-05-2019

DOI: 10.24875/CIRUE.M19000202

Cir Cir (ENG). 2020;88(4):442-449

Contents available at PubMed

www.cirugiaycirujanos.com

2444-0507/© 2019 Academia Mexicana de Cirugía. Published by Permanyer. This is an open access article under the CC BY-NC-ND license (<http://creativecommons.org/licenses/by-nc-nd/4.0/>).

cuatro (33%) y del abordaje endoscópico endonasal en tres (25%). La resección total macroscópica se logró en ocho pacientes (67%). Cinco pacientes (42%) se sometieron a una segunda operación debido a enfermedad recurrente o progresiva. La tasa de complicaciones quirúrgicas fue del 8,3%. La supervivencia libre de progresión fue de 41 meses y la supervivencia media global fue de 63,6 meses. **Conclusiones:** La resección quirúrgica seguida de radioterapia y quimioterapia para la enfermedad metastásica y recurrente proporciona el mejor resultado en términos de supervivencia y recurrencia. Hasta donde sabemos, esta es la primera serie de casos reportados en México.

Palabras Clave: Neuroblastoma olfatorio. Kadish. Hyams. Base del cráneo. Abordaje craneofacial. Abordaje endoscópico endonasal.

Introduction

Olfactory neuroblastoma (ONB) is a rare malignant neoplasm that arises at the upper nasal cavity and represents 3-5% of all sinonasal malignancies^{1,2}. The most common symptoms are nasal obstruction, recurrent epistaxis, headache, facial pain, sinusitis, and anosmia. The advanced disease presents with diplopia, proptosis, decreased visual acuity, frontal lobe syndromes, and seizures¹. ONB exhibits variable biological and clinical behavior, ranging from indolent to highly aggressive tumor with the potential of regional and distant metastases. Given the anatomic location and rarity of ONB, it has been difficult to determine the optimal treatment strategy. A multimodal approach is recommended as most of the cases present at an advanced stage. Complete surgical resection followed by post-operative radiotherapy is the standard of care and provides the best outcome in terms of survival and recurrence¹.

Materials and methods

We completed a retrospective analysis of patients with ONB treated at the National Cancer Institute, Mexico City from January 2011 to January 2018; a total of 12 cases were identified. Patients records were reviewed for demographic and clinical data including debut symptoms, modified Kadish stage, Hyams grade, surgical approach (transcranial or endoscopic), extent of resection, complications of treatment (surgery and radiotherapy), functional status according to Karnofsky scale (KPS), recurrence, follow-up, and overall survival.

The local Institutional Review Board (Ethics and Research Committees) approved reviewing the medical files of the patients.

Results

We found 12 patients with the diagnosis of ONB (Table 1), 11 males (92%) and 1 female (8%) with a mean

age of 48 years. The most common symptoms were nasal obstruction in 10 cases (83%), craniofacial pain in 7 cases (58%), and epistaxis in 7 cases (58%). According to the modified Kadish staging, the proportion of B, C, and D stage was 16%, 58% or 25%, respectively. Regarding Hyams classification, the proportion of Hyams 1, 2, or 3 was 25%, 50% or 25%, respectively. Surgery was the mainstay treatment in all cases. The most common surgical approach was craniofacial in 5 cases (42%), followed by the transfacial in 4 cases (33%) and the endonasal endoscopic approach in 3 cases (25%).

In terms of surgical resection, the craniofacial approach achieved gross total resection (GTR) in 4 patients (80%) and subtotal resection (STR) in 2 patients (20%). The transfacial group had GTR in 3 patients (66%) and STR in 1 patient (33%), while the endoscopic endonasal group achieved GTR in 1 patient (33%) and STR in 2 patients (66%) (Figs. 1-4).

After surgery, all patients received radiotherapy ranging from 30 to 70 Gy in 10 to 32 sessions, depending on the clinical response.

Five patients (42%) underwent a second operation due to recurrent/progressive disease. Three patients (66%) were re-operated through endoscopic endonasal approach and 2 cases (33%) with the transfacial approach.

Cisplatin, the most commonly used chemotherapy regimen, was used in 2 patients with recurrent disease.

We documented metastases in 9 cases: one to sagittal sinus³, frontal and parietal lobes (Fig. 5), 1 to the parotid gland, 1 to the left orbit, and 6 had cervical ganglia metastases. None of the neck nodes metastases was resected and instead received radiotherapy.

In terms of surgical complications, there was 1 patient with frontal lobe syndrome after surgery, and 3 patients with transient diminished visual acuity and diplopia with full recovery at follow-up. Our surgical complication rate was 8.3%. Progression-free survival was 41 months, like other literature reports⁴⁻¹¹. The mean survival was 63.6 months (Fig. 6).

Post-operative KPS is not usually reported in the ONB series. In our series, KPS improved in 4 patients

Table 1. Demographic data

Mean age (SD)	48.8 (10.9)
Gender (%)	
Male	11 (92)
Female	1 (8)
Symptoms (%)	
Nasal obstruction	10 (83)
Local pain	7 (58)
Epistaxis	7 (58)
Kadish stage (%)	A n = 0 (0) B n = 2 (17) C n = 7 (58) D n = 3 (25)
Hyams grade (%)	1 n = 3 (25) 2 n = 6 (50) 3 n = 3 (25)
Surgical approach	
First surgery: (%)	
Craniofacial	n = 5 (42)
Transfacial	n = 4 (33)
Endoscopic	n = 3 (25)
Second surgery: (%)	
Endoscopic	n = 3 (60)
Transfacial	n = 2 (40)
Gross total resection	8 (67%)
Subtotal resection	4 (33%)
Radiotherapy dose (%)	
60 Gy in 30 Fx	3 (25)
30 Gy in 10 Fx	3 (25)
Other (range 45-70Gy) in 25-35Fx	6 (50)
Chemotherapy	
Cisplatin	n = 2 (16%)
Median KPS pre-operative	95
Median KPS post-operative	90
Median pain ventilator-associated event pre-operative	5.5
Median pain ventilator-associated event post-operative	2.5
Mortality	1 (8%)
Mean survival (SD) months	63.6 (50)
Mean follow-up (SD) months	41.1 (38)

KPS: Karnofsky scale.

(40%), did not change in 4 patients (40%), and worsened in 3 patients (30%). One patient (8%) died due to progression of the disease.

In general terms, the results of this retrospective clinical analysis (Table 1) are consistent with what has been reported in other series of ONB cases (Table 2).

Discussion

ONB is a rare malignant neoplasm that was first described in 1924 by Berger, Luc, and Richard, and given

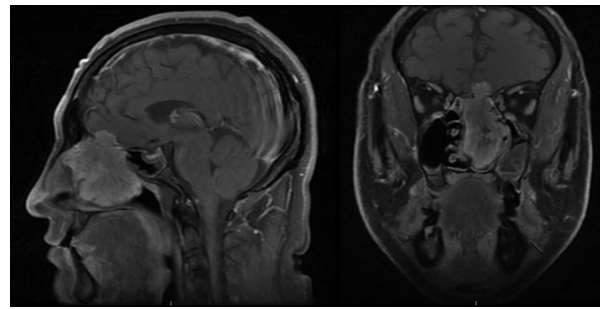

Figure 1. Pre-operative sagittal and coronal T1-weighted imaging of olfactory neuroblastoma in the nasal cavity invading anterior fossa through lamina cribrosa.

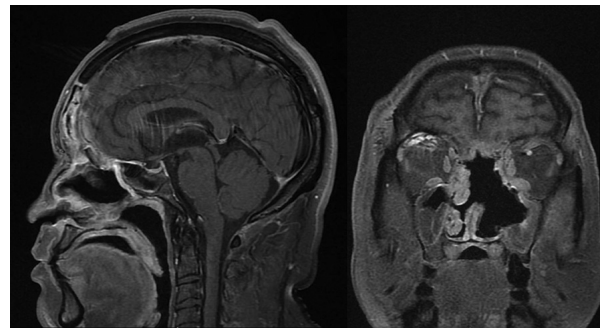

Figure 2. Post-operative magnetic resonance imaging T1-weighted imaging of the case in figure 1. A combined cranionasal approach was performed to achieve resection.

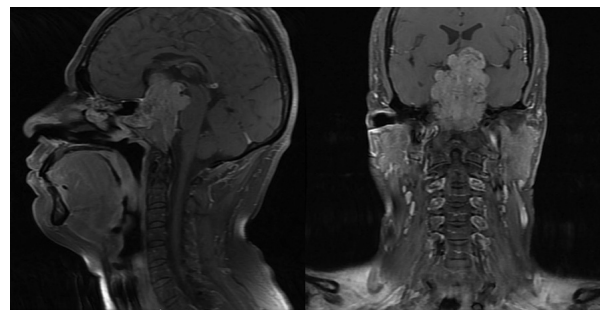

Figure 3. Pre-operative sagittal and coronal magnetic resonance imaging T1-weighted imaging of an unusual case of olfactory neuroblastoma with intra, supra, and retrosellar extension.

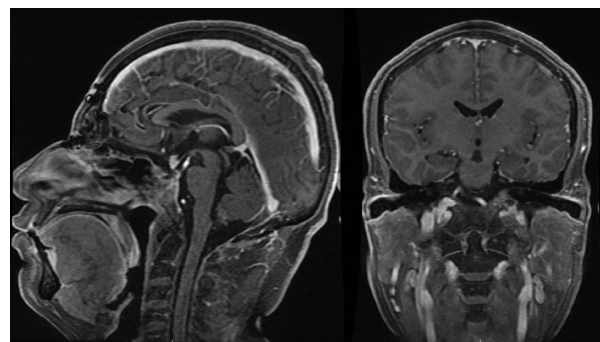

Figure 4. Post-operative sagittal and coronal magnetic resonance imaging T1-weighted imaging T1WI of figure 3. A combined transcranial and endonasal approach was used to achieve complete surgical resection.

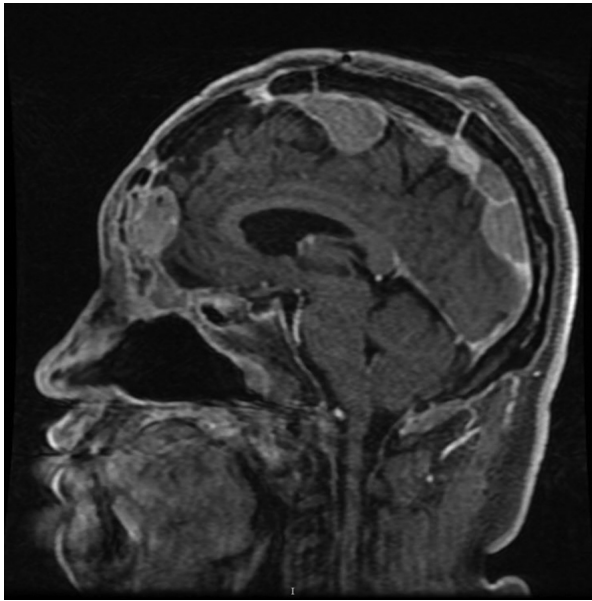

Figure 5. Distant meningeal metastases of olfactory neuroblastoma through the superior sagittal sinus.

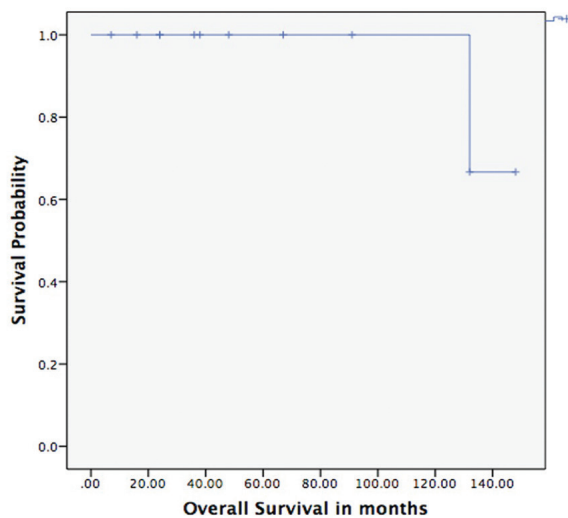

Figure 6. Kaplan-Meier survival.

the name *esthésioneuroépithéliome olfactif*². ONB is believed to originate from the cribriform plate, the Jacobson's organ (vomeronasal organ), sphenopalatine ganglion, olfactory placodes, and the Loci's ganglion (*nervus terminalis*)¹³; nonetheless, the exact histogenesis of this tumor is not clearly defined^{1,14}.

Diagnostic workup

After a clinical suspicion is raised, the imaging routine should include both a high-resolution contrast-enhanced computed tomography (CT) scan of the paranasal sinuses and neck and contrast-enhanced

magnetic resonance imaging of the head and paranasal sinuses. The former is for evaluation of bony erosion of the orbit, skull base, and cervical lymph node involvement; the latter is best suited to delineate orbital, dural, and intracranial extension. Given that differential diagnosis of ONB from non-ONB tumors can be challenging, tissue diagnosis is essential.

Histology

ONB has a lobular architecture composed of small, round blue cells with high nuclear to cytoplasmic ratio, hyperchromatic chromatin, and rare nucleoli. True neural rosettes (Flexner-Wintersteiner) may be observed, while pseudorosettes (Homer Wright) are present in 30% of cases^{1,15}. On the immunohistochemistry staining, this tumor demonstrates diffuse positivity with neuron-specific enolase, synaptophysin, chromogranin, Class III beta-tubulin and EPCAM, and variable S-100 positivity and negative FLI-1 which rule out the diagnosis of peripheral neuroectodermal tumor/Ewing sarcoma; the Ki-67 reveals a moderate to high proliferation index of 10-50%¹.

Tumors commonly confused with ONB include sinonasal undifferentiated carcinoma, sinonasal neuroendocrine carcinoma, small cell carcinoma, Ewing sarcoma/PNET, pituitary adenoma, melanoma, paraganglioma, lymphoma, and rhabdomyosarcoma¹⁵.

Grading

In 1988, Hyams et al.¹⁶ developed a grading system which stratifies ONB into four groups from well-differentiated (Grade I) to the least differentiated (Grade IV) based on mitotic activity, nuclear pleomorphism, rosette formation, necrosis, disorganized architecture, and sparse fibrillary matrix (Table 3). It is a complex and subjective system and the distinction between grades is arbitrary; therefore, there is a tendency to group these categories into a low grade (Grade I/II) and high Grade (III/IV)¹. There has been growing evidence that Hyams grading correlates with the outcome of ONB and can be used as a prognostic indicator and guide the selection of adjuvant therapies¹.

Staging

The Kadish classification¹⁷ was the first staging system and is popular given its simplicity and ease of application: a tumor limited to the nasal cavity, B involvement of the paranasal sinuses, and C extension

Table 2. Other series of cases of olfactory neuroblastoma reported in the literature

Series	Patients (n)	Tumor-node-metastasis	HYAMS	Kadish	RT/Chemo	Approach	Follow-up (months)	Progression-free survival	OS	Extent of resection	Mortality	Complications	KPS
Nakagawa et al. ⁴	22	T1: 27% T2: 41% T3: 23% T4: 9%	I: 9% II: 86.5% III: 4.5%	A: 18% B: 23% C: 59%	91% RT	Endoscopic	11-104 Mean 44	95.5% at 5 years	NR	95.5% GTR 21 of 22 patients	No	10% cerebrospinal fluid leaks	NR
Rimmer et al. ⁵	95	T1: 27% T2: 28.4% T3: 11.6% T4: 32.6	NR	A: 72% B: 59% C: 47%	RT: 32.6% chemo 33.6%	65 Craniofacial 30 Endoscopic	1-309 Mean 88.6	80% at 5 years and 62.8% at 10 years	83.4% at 5 years and 76.1% at 10 years	NR	21	NR	NR
Nalavenkata et al. ⁶	113	NR	I: 6.2% II: 31.9% III: 28.3% IV: 5.3% indeterminate: 28.3%	A: 9.7% B: 26.5% C: 63.5%	RT: 72.5%	Endoscopic 59.3% patients Endoscopic assisted 16.8% open craniofacial 20.4%	41.5 Median	92.4% at 5 years and 79.6% at 10 years	205 months	70.8 % GTR 24.8 STR	NR	3.5% Postoperative infections, 4.4 % neurologic deficits, 1.8 epistaxis, 7.1% cerebrospinal fluid leaks	NR
Bell et al. ⁷	124	T1/T2: 14% T3: 16% T4: 52%	I/II: 62% III/IV: 21%	A: 16% B: 33% C: 43% D: 8%	RT: 76% Chemo: 36%	Endoscopic: 32% craniofacial: 68%	63	60% at 5 years	75% at 5 years	56% GTR	NR	NR	NR
Yuan et al. ⁸	44	T1: 13.6% T2: 34.1% T3: 29.5% T4: 22.7%	NR	A: 6.8% B: 36.4% C: 27.3% D: 29.5%	RT: 70.4% Chemo: 58.9 %	No surgery: 47.7% open craniofacial: 20.5% endoscopic assisted: 11.4% endoscopic: 22.6%	27-198 median 84	39.1% at 5 years and 21.7% at 10 years	42.7 at 5 years and 28% at 10 years	NR	NR	NR	90-100: 31.8% 80-90: 68.2% (preoperative)
Bartel et al. ⁹	9	NR	I/II: 56% III/IV: 44%	A: 11% B: 22% C: 66.7%	RT: 100% Chemo: 44.4%	endoscopic: 44.4% combined: 44.4% craniofacial: 11.1%	10-107 mean 52.5	88.9% at 5 years	88.9% at 5 years	NR	1 died at 40 months	NR	NR
Banuchi et al. ¹⁰	57	NR	NR	A: 23% B: 35% C: 33% D: 9%	RT: 75%	Surgery: 92% open: 77% endoscopic assisted: 11% endoscopic: 8% craniotomy: 4%	68	For Kadish A: 69%, B: 56%, C: 46%, D: 0% at 10 years	85% at 5 years and 75% at 10 years	NR	NR	NR	NR
Xiong et al. ¹¹	187	NR	NR	A: 12.3% B: 25.7% C: 60.4%	RT: 81.8% Chemo: 19.8%	Surgery: 79%	1-204 mean 81	57.5% at 3 years	66.7% at 3 years	GTR: 77.4% STR: 22.6%	NR	NR	NR

GTR: gross total resection; KPS: Karnofsky scale; STR: subtotal resection; RT: radiation therapy; NR: no reported.

Table 3. Hyams histopathological grading¹⁶

Grade	Lobular architecture preservation	Mitotic index	Nuclear pleomorphism	Fibrillary matrix	Rosettes	Necrosis
I	+	None	None	Prominent	HW	None
II	+	Low	Moderate	Present	HW	None
III	+/-	Moderate	Prominent	Low	FW	Rare
IV	+/-	High	Marked	Absent	None	Frequent

HW: homer wright rosettes; FW: Flexner-Wintersteiner rosettes.

Table 4. Dulguerov-Calcaterra tumor-node-metastasis staging system¹⁹

Stage	Characteristics
T1	Tumor involving the nasal cavity and/or paranasal sinuses (excluding sphenoid), sparing the most superior ethmoidal cells
T2	Tumor involving the nasal cavity and/or paranasal sinuses (including the sphenoid), with extension to or erosion of the cribriform plate
T3	Tumor extending into the orbit or protruding into the anterior cranial fossa
T4	Tumor involving the brain
N0	No cervical lymph node metastases
N1	Presence of cervical lymph node metastases
M0	No metastases
M1	Metastases

beyond the paranasal sinuses. In 1993, Morita et al.¹⁸ proposed a modification by adding Stage D for those with cervical lymph node or distant metastases.

Dulguerov and Calcaterra¹⁹ proposed a tumor-node-metastasis staging system (also known as the University of California, Los Angeles staging system) with a more detailed description of tumor extension, lymph node, and distant metastases (Table 4).

Treatment modalities

Surgery

The mainstay of treatment is surgery. It provides proper tissue samples for histopathological diagnosis and prognosis and relief of compression symptoms. Various surgical approaches are possible, with the traditional standard of care being an anterior craniofacial approach that comprises lateral rhinotomy, midfacial degloving, or Weber-Ferguson incision with maxillectomy, and/or

sinusotomies, along with a bifrontal craniotomy. After resection, a vascularized anterior pedicled pericranial flap can be harvested to re-establish the division between the intranasal and intracranial spaces². A 2012 international cooperative study of 17 centers reported a 5-year overall survival of 78% and a 5-year recurrence free-survival of 64% with craniofacial resection²⁰.

In cases of more extensive local invasion, endoscopic techniques may also complement transcranial approaches in view of optimizing oncologic margins. Recently, the combined cranionasal approach incorporates endonasal endoscopic resection of accessible portions of the tumor from below with a bifrontal craniotomy to address areas of significant intracranial pathology, with the avoidance of a facial incision². Komotar et al.²¹ made a systematic review comparing open, endoscopic, and endoscopically assisted approaches. The endoscopically assisted group demonstrated a higher proportion of GTR s (100 vs. 85%) and negative margins (95 vs. 77%), a lower incidence of local recurrence (16 vs. 22%), and a higher incidence of disease free survival (81 vs. 61%) compared with the open group. Nonetheless, the open group had a longer median follow-up time compared with the endoscopically assisted group, which may have influenced reports of relapse-free survival rates.

Description of techniques and approaches varies among literature, but the overall concept is a systematic dissection of all adjacent paranasal sinuses thereby providing wide surgical exposure of the tumor pedicle to the anterior skull base allowing for complete resection with oncologic margins. Surgery entails the risk of pneumatocele, cerebral edema, cerebrospinal fluid leak, meningitis, cerebral abscess, and cognitive sequelae due to frontal lobe syndrome. Regarding purely endoscopic endonasal approaches, one must consider its limits: spread of the tumor inside the frontal sinuses, invasion of the dura laterally and above the orbits, and invasion of the craniofacial skeleton. Although questionable, a wide intradural extension of the tumor should be considered.

Prospective, randomized controlled trials comparing survival outcomes of open versus purely endoscopic resections of ONB will likely never be done because of the rarity of this tumor as well as the need for a prolonged follow-up given its tendency for late recurrence².

Adjuvant therapeutic modalities

Radiotherapy

Post-operative radiotherapy improves local control of the disease. However, for early stages (Kadish A or B)¹ with negative resection margins, radiation is still questionable, and surgery alone might be enough. There is always a concern regarding the potential complications of the adjuvant radiation; however, with the advancement of radiation technologies, conformal techniques such as intensity-modulated radiotherapy and proton beam therapy have shown better outcomes improving local control and minimizing toxicity. There is no consensus regarding optimal dose delivery to the tumor bed.

Chemotherapy

Chemotherapy has a role only in advanced disease with distant metastatic tumors, recurrent tumor, or unresectable disease². In the neoadjuvant setting, it decreases the size of the tumor, relief some compressive symptoms and helps in the complete surgical resection. It can be given in concomitance with radiation in an adjuvant setting for better results. The common drugs used are cisplatin, etoposide, adriamycin, vincristine, and cyclophosphamide²². The preferred chemotherapy regimen is cisplatin (33 mg/m² daily) and etoposide (100 mg/m² daily) for 3 days. Cisplatin is administered over 1 h in 250 mL normal saline after prehydration with 1 L normal saline over 1-2 h. Etoposide is given over 1 h in 250-mL 5% dextrose in water.

Management of the neck

Cervical lymphadenopathy at presentation is seen in 5-8% of patients^{2,22} and up to 30% of cases will have eventual involvement². Patients with the advanced local disease should have a CT scan for neck metastases and regional treatment in the form of neck dissection and post-operative radiation therapy at the same time of management of the primary tumor in case of positive neck nodes²². In a retrospective analysis, Howell et al.²³

described the pattern of regional ONB spread. Lymph node neck level II was most frequently involved in over 90% of cases, Levels I and III were involved in over 50% of cases and retropharyngeal nodes were positive in over 40% of cases. Levels IV and V were only involved in cases of widely disseminated neck metastases.

Distant metastases

In a systematic review and meta-analysis of 48 studies totaling 118 patients, Marinelli et al.²⁴ found that, although rare, the most common location of distant metastatic disease was the bones (40%), drop spinal metastases (29%), and lungs (29%). Chemotherapy in combination with surgery and/or radiation exhibited the best overall survival when compared to monotherapy and no treatment ($p < 0.001$). Platinum-based chemotherapy was most commonly utilized but did not provide a survival benefit when compared with all other regimens.

Prognosis and long-term follow-up

A meta-analysis of 26 studies ($n = 390$ patients) reported a mean overall survival at 5 years of 45% (SD 22), mean disease-free survival of 52% at 2 years (SD 21), 45% at 3 years (SD 23), and 41% at 5 years (SD 21). Few studies in the meta-analysis reported 10-year survival data, with an average of 52% (SD 27). Patients with metastases in cervical lymph nodes (on average 5% of the total) the survival was 29%, compared with 64% for patients with N0 disease (odds ratio 5.1). Survival according to the treatment modalities was 65% for surgery plus radiotherapy, 51% for radiotherapy and chemotherapy, 48% for surgery alone, 47% for surgery plus radiotherapy and chemotherapy, and 37% for radiotherapy alone¹⁴. Currently, the ideal modality, timing, and frequency of follow-up visits are not defined but should include clinical, endoscopic, and radiologic evaluation for at least 10 years given the ONB tendency for late recurrence. In our institution, we perform follow-up every 3 months during the 1st year, every 4 months for 3 years, then annually.

Limitations

Several limitations to this study warrant discussion, including that it is a single-center retrospective clinical study with a small sample size that limits the ability to

perform meaningful statistical analyses beyond comparison with other series.

Conclusion

Currently, there are no formal guidelines outlining the treatment of ONB. There are four main factors that lead to the many opinions and controversies about diagnosis and management of ONB: (1) no individual clinician or institution will have more than a few cases a year; (2) ONB can easily be confused with other neoplasm of the nasal cavity; (3) the varying biological and clinical behavior ranging from relative indolent tumor to highly aggressive neoplasms with rapid, widespread metastases and tendency for late recurrence, and (4) the lack of large, multi-institutional, well-controlled prospective analyses limits meaningful conclusion regarding the best treatment modalities. Surgery, followed by radiotherapy, and chemotherapy for metastatic and recurrent disease, remain the mainstay of the treatment for ONB. Transdisciplinary research of ONB at the genetic and molecular level is needed.

Conflicts of interest

The authors certify that there is no conflict of interest with any financial organization regarding the material discussed in the manuscript.

Funding

This research did not receive any specific grant from funding agencies in the public, commercial, or not-for-profit sectors.

Ethical disclosures

Protection of human and animal subjects. The authors declare that no experiments were performed on humans or animals for this study.

Confidentiality of data. The authors declare that they have followed the protocols of their work center on the publication of patient data.

Right to privacy and informed consent. The authors declare that no patient data appear in this article.

References

1. Abdelmeguid AS. Olfactory neuroblastoma. *Curr Oncol Rep.* 2018;20:7.
2. Schwartz JS, Palmer JN, Adappa ND. Contemporary management of esthesioneuroblastoma. *Curr Opin Otolaryngol Head Neck Surg.* 2016;24:63-9.
3. Hernández-Estrada A, Reyes-Soto G, Cacho-Díaz B, Ortiz-Leyva RU, Reyes Pérez JA, Varela MH, et al. Trans-sinus approach for total resection of esthesioneuroblastoma recurrence: case report and review of the literature. *J Surg Proced Tech.* 2017;2:1-6.
4. Nakagawa T, Kodama S, Kobayashi M, Sanuki T, Tanaka S, Hanai N, et al. Endoscopic endonasal management of esthesioneuroblastoma: a retrospective multicenter study. *Auris Nasus Larynx.* 2018;45:281-5.
5. Rimmer J, Lund VJ, Beale T, Wei W, Howard D. Olfactory neuroblastoma: a 35-year experience and suggested follow-up protocol. *Laryngoscope.* 2014;124:1542-9.
6. Nalavenkata SB, Sacks R, Adappa ND, Palmer JN, Purkey MT, Feldman MD, et al. Olfactory neuroblastoma: fate of the neck—a long-term multicenter retrospective study. *Otolaryngol Head Neck Surg.* 2016;154:383-9.
7. Bell D, Saade R, Roberts D, Ow TJ, Kupferman M, DeMonte F, et al. Prognostic utility of Hyams histological grading and Kadish-Morita staging systems for esthesioneuroblastoma outcomes. *Head Neck Pathol.* 2015;9:51-9.
8. Yuan Y, Ye J, Qiu H, Niu S, Wen B, Wang D, et al. Exploration of the optimal treatment regimes for esthesioneuroblastoma: a single center experience in China. *J Cancer.* 2018;9:174-81.
9. Bartel R, Gonzalez-Compta X, Cisa E, Cruellas F, Torres A, Rovira A, et al. Importance of neoadjuvant chemotherapy in olfactory neuroblastoma treatment: series report and literature review. *Acta Otorrinolaringol Esp.* 2018;69:208-13.
10. Banuchi VE, Dooley L, Lee NY, Pfister DG, McBride S, Riaz N, et al. Patterns of regional and distant metastasis in esthesioneuroblastoma. *Laryngoscope.* 2016;126:1556-61.
11. Xiong L, Zeng XL, Guo CK, Liu AW, Huang L. Optimal treatment and prognostic factors for esthesioneuroblastoma: retrospective analysis of 187 Chinese patients. *BMC Cancer.* 2017;17:254.
12. Berger L, Luc R, Richard D. L'esthesioneuroepitheliome olfactif. *Bull Assoc Fr Etude Cancer.* 1924;13:410-21.
13. Su SY, Bell D, Hanna EY. Esthesioneuroblastoma, neuroendocrine carcinoma, and sinonasal undifferentiated carcinoma: differentiation in diagnosis and treatment. *Int Arch Otorhinolaryngol.* 2014;18:S149-56.
14. Dulguerov P, Allal AS, Calcaterra TC. Esthesioneuroblastoma: a meta-analysis and review. *Lancet Oncol.* 2001;2:683-90.
15. Montone KT. The differential diagnosis of sinonasal/nasopharyngeal neuroendocrine/neuroectodermally derived tumors. *Arch Pathol Lab Med.* 2015;139:1498-507.
16. Hyams V, Batsakis J, Michaels L. Tumors of the Upper Respiratory Tract and Ear. Armed Forces Institute of Pathology Fascicles, 2nd Series. Washington: American Registry of Pathology Press; 1988.
17. Kadish S, Goodman M, Wang CC. Olfactory neuroblastoma. A clinical analysis of 17 cases. *Cancer.* 1976;37:1571-6.
18. Morita A, Ebersold MJ, Olsen KD, Foote RL, Lewis JE, Quast LM. Esthesioneuroblastoma: prognosis and management. *Neurosurgery.* 1993;32:706-14.
19. Dulguerov P, Calcaterra T. Esthesioneuroblastoma: the UCLA experience 1970-1990. *Laryngoscope.* 1992;102:843-9.
20. Patel SG, Singh B, Stambuk HE, Carlson D, Bridger PG, Cantu G, et al. Craniofacial surgery for esthesioneuroblastoma: report of an international collaborative study. *J Neurol Surg B Skull Base.* 2012;73:208-20.
21. Komotar RJ, Starke RM, Raper DM, Anand VK, Schwartz TH. Endoscopic endonasal compared with anterior craniofacial and combined cranio-nasal resection of esthesioneuroblastomas. *World Neurosurg.* 2013; 80:148-59.
22. Kumar R. Esthesioneuroblastoma: multimodal management and review of literature. *World J Clin Cases.* 2015;3:774-8.
23. Howell MC, Branstetter BF 4th, Snyderman CH. Patterns of regional spread for esthesioneuroblastoma. *AJNR Am J Neuroradiol.* 2011;32: 929-33.
24. Marinelli JP, Janus JR, Van Gompel JJ, Link MJ, Foote RL, Lohse CM, et al. Esthesioneuroblastoma with distant metastases: systematic review and meta-analysis. *Head Neck.* 2018;40:1-9.