

The efficacy of transversalis fascia plane block in pediatric inguinal herniotomy: a randomized controlled study

Eficacia del bloqueo del plano de la fascia transversal en la reparación de la herniotomía inguinal pediátrica: estudio controlado aleatorizado

Elif O. Ahiskalioglu¹, Erkan C. Celik^{1*}, Binali Firinci², Miraç S. Ozkal¹, Ibrahim H. Tor³, Irem Ates¹, Ozgur Ozmen¹, and Ali Ahiskalioglu¹

¹Department of Anesthesiology and Reanimation, Ataturk University School of Medicine; ²Department of Pediatric Surgery, Ataturk University School of Medicine; ³Department of Anesthesiology and Reanimation, Health Sciences University Erzurum Regional Training and Research Hospital, Erzurum, Turkey

Abstract

Objective: The post-operative analgesic efficacy of transversalis fascia plane (TFP) block is controversial in pediatric patients undergoing herniotomy. This study aims to compare the efficacy of TFP block and standard analgesic methods. **Method:** Sixty patients aged 1-8 years who underwent the open procedure of herniotomy were randomly divided into two groups TFP block ($n = 30$) or control group ($n = 30$). The TFP group received 0.25% bupivacaine at 0.5 mL/kg. Routine analgesia protocol was applied to Group C. Pain scores (FLACC), family satisfaction, block complications, nausea, sedation score, and additional analgesic requirements were recorded. **Results:** FLACC pain scores at post-anesthesia care unit (PACU), 1st, 2nd, and 4th h were statistically significantly lower in Group TFP compared to group control ($p < 0.05$). Three patients in Group TFP and 12 in group control required rescue analgesics at PACU ($p = 0.015$). Ibuprofen was required in two patients in Group TFP and 11 in Group Control ($p = 0.010$). Parental satisfaction is higher in the TFP group than in Group Control ($p < 0.001$). There was no statistically significant difference between the groups in terms of post-operative nausea and sedation scores ($p > 0.05$). **Conclusion:** We conclude that TFP block in pediatric patients is an appropriate approach as a part of multimodal analgesia. It creates fewer pain scores in the early post-operative period, requires less additional analgesia, and increases family satisfaction.

Keywords: Inguinal hernia repair. Herniotomy. Pediatric. Post-operative analgesia. Transversalis fascia plane block.

Resumen

Objetivo: Comparar la eficacia del bloqueo del plano de la fascia transversal (PFT) y de los métodos analgésicos estándar. **Método:** Sesenta pacientes de 1-8 años de edad sometidos a procedimiento abierto de herniotomía unilateral se dividieron aleatoriamente en dos grupos: bloqueo PFT ($n = 30$) y control ($n = 30$). El grupo PFT recibió bupivacaína al 0.25% a razón de 0,5 ml/kg, y en el grupo control se aplicó un protocolo de analgesia de rutina. Se registraron puntuaciones de dolor (FLACC), satisfacción familiar, complicaciones del bloqueo, náuseas, puntuación de sedación y necesidades analgésicas adicionales. **Resultados:** Las puntuaciones de dolor FLACC en unidad de cuidados postanestésicos (PACU) a las 1, 2 y 4 horas fueron más bajas en el grupo PFT que en el grupo control, con una diferencia estadísticamente significativa ($p < 0.05$). Tres pacientes en el grupo PFT y 12 en el grupo control requirieron analgésicos de rescate en PACU ($p = 0.015$). Dos pacientes del grupo PFT y 11 del grupo control requirieron ibuprofeno ($p = 0.010$). La satisfacción de los padres fue mayor en el grupo PFT ($p < 0.001$). No hubo diferencias estadísticamente significativas en términos de náuseas posoperatorias y puntuaciones de sedación ($p > 0.05$).

*Correspondence:

Erkan C. Celik

E-mail: drerkancem@yahoo.com

Date of reception: 03-01-2024

Date of acceptance: 28-03-2024

DOI: 10.24875/CIRUE.M24000807

Cir Cir (Eng). 2025;93(1):13-20

Contents available at PubMed

www.cirugiaycirujanos.com

2444-0507/© 2024 Academia Mexicana de Cirugía. Published by Permanyer. This is an open access article under the terms of the CC BY-NC-ND license (<http://creativecommons.org/licenses/by-nc-nd/4.0/>).

Conclusiones: *Concluimos que el bloqueo del PFT en los pacientes pediátricos es un abordaje apropiado como parte de la analgesia multimodal. Crea menos puntuaciones de dolor en el período posoperatorio temprano, requiere menos analgesia adicional y aumenta la satisfacción familiar.*

Palabras clave: *Reparación de hernia inguinal Herniotomía. Pediatría. Analgesia posoperatoria. Bloqueo del plano de la fascia transversal.*

Introduction

Inguinal hernia is a frequently encountered problem among pediatric patients requiring surgical intervention that occurs due to failure of processus vaginalis closure¹⁻⁴. Its incidence is approximately 1-5% in full-term babies, and it is 6 times more common in boys⁵.

Understanding the surgical procedure thoroughly during a case enhances the anesthesiologists' vision of the anesthetic and analgesic techniques and algorithms they are to use. The open procedure of herniotomy involves separation of the hernia sac from the neighboring structures such as cremasteric muscle, round ligament, vas deferens or the testicular vessels; through a peritoneal incision⁶. There are different options in inguinal hernia surgery, such as laparoscopic and open surgeries. Open surgery is generally recommended for boys, unilateral female hernias, premature newborns, unsuccessful laparoscopic repairs, patients with comorbidities, and cases where technical equipment is inadequate⁷.

A complicated fiber network from the ilioinguinal (II), iliohypogastric (IH), and genitofemoral (GFN) nerves innervates the inguinal region. The origin of II and IH nerves is the first lumbar (L1) spinal nerve root, sometimes with addition from the 12th thoracic nerve root. Besides, L1 and L2 nerve roots make up the GFN⁸. Therefore, where one targets efficient pain control for inguinal hernia repair surgery, sensorial blockage of the cutaneous branches of subcostal (T12), ilioinguinal (L1), and iliohypogastric (T12-L1) nerves becomes vital. These nerves run in the transversalis fascia before entering the plane between the transversus abdominis and internal oblique muscles. After passing through the transversus abdominis plane, these nerves emerge into the plane between the external and internal oblique muscles and finally provide the lateral cutaneous branches^{8,9}.

Although herniotomy is an outpatient surgery, severe pain may occur in the post-operative period and relief of post-operative pain is multifactorial¹⁰. Transversalis

fascia plane (TFP) block has been favored during several procedures like inguinal herniotomy, C/S and iliac crest bone harvesting in adult population, so far¹¹⁻¹⁴. In 2018, the first report on TFPB application after C/S was published, where effective post-operative analgesia was guaranteed¹⁵. The first pediatric report of TFP block was by Ahiskalioglu et al. in two different cases; reimplantation of the ureter into the urinary bladder and unilateral inguinal herniorrhaphy operations¹⁶.

We hypothesized that performing TFP block would be more efficient for analgesia compared with the standard analgesia protocol. The primary goal of this study is to evaluate the effect of TFPB on post-operative analgesia scores in the pediatric population having open inguinal hernia repair surgery. The secondary aims are to investigate analgesic consumption and parent satisfaction.

Method

The Ethical Committee of Ataturk University's ethical approval was attained for this prospective randomized study 29/11/2018-7/3), and registration before patient enrollment with a clinical trial registry (ClinicalTrials.gov, NCT04272320) on February 17, 2020, was performed. Sixty American Society of Anesthesiologists (ASA) Classification I-II patients aged 1-8 years who had unilateral open inguinal hernia repair surgery from September 2021 to January 2022 were included in the study. The patients with a history of clinically significant cardiac, hepatic, renal, or neurological dysfunction, coagulopathy, known allergies to amide local anesthetics, and systemic or local infection at the puncture site were to be excluded from this study.

Patients were randomly assigned to two equal groups using Microsoft Office 365 Excel (Microsoft, Redmond, WA, USA) with the RAND function. In the operating room, an anesthesiologist who was not involved in the study used and opened an opaque sealed envelope. Patients were assigned at random to either the TFP block group (Group TFPB, n = 30) or the control group

(Group C, $n = 30$). Patients were assigned at random to either the TFP block group (Group TFPB, $n = 30$) or the control group (Group C, $n = 30$) on the basis of the patient randomization chart.

For premedication, 15 min. before transfer to the operation room, 0.03 mg/kg midazolam was given to patients with IV access. For the ones without IV access, 1 mg/kg oral midazolam was given 30 min. before transfer to the operation room. Vascular access was obtained (22 or 24-gauge IV) after induction with sevoflurane and loss of the eyelash reflex. On delivery in the operation room, heart rhythm and heart rate by electrocardiogram, non-invasive blood pressure measurement, and peripheral oxygen saturation (SpO_2) were monitored, and end-tidal CO_2 ($EtCO_2$) was recorded intraoperatively. Induction of anesthesia was performed with sevoflurane, Fentanyl 1 μ g/kg, and Rocuronium 0.6 mg/kg, then rapid serial intubation was carried out. After intubation, ventilation parameters were adjusted to meet these values; $EtCO_2$ of 30-35 mmHg, FiO_2 of 50%, tidal volume 6-7 mL/kg, and ventilation support was initiated. Anesthesia maintenance was provided with sevoflurane (Sevorane, Abbott) 2-3% and rocuronium 0.1 mg/kg intermittently if necessary. Before extubation, all patients were given atropine and neostigmine for reversal as clinical routine practice.

For Group 1 patients, after intubation, a TFP block was performed under aseptic conditions with Xperius™ US systems (Xperius™ Ultrasound System, B. Braun, Melsungen, Germany) with high-frequency linear ultrasound (L12-4 MHz). The patients were placed in the supine position, and the ultrasound probe was placed in a transverse orientation on the abdominal wall so that the external and internal oblique muscles and transverse abdominis muscles were all included in the ultrasound image. Moving the probe laterally, perinephric fat layer, transversalis fascia, and quadratus lumborum muscle were visualized. The sonovisible 50 mm needle was advanced until its tip reached the perinephric fat layer, and after ensuring negative aspiration of blood 0.5-1 mL of 0.9% NaCl as a test dose of was used to confirm appropriate needle tip placement. 0.25% bupivacaine of 0.5 mL/kg volume was used for this procedure (Figs. 1 and 2).

For patients in Group 2, standard analgesia protocol was used, and wound infiltration was applied with 0.2 mL/kg volume of 0.25% bupivacaine before surgical incision.

Surgical procedures

The surgical procedure began with an incision along the inguinal skin crease. On exploration, a hernial sac was discovered without any opening in the inguinal canal. High ligation was carried out using one transfixion and one free ligation. Subsequently, the surgical procedure concluded by suturing the subcutaneous tissue and the skin separately using interrupted sutures.

Post-operative analgesia management

All patients received 15 mg/kg paracetamol every 6 h. The primary outcome of this study was designed to be FLACC pain scores postoperatively, at 30 min., 1, 2, 4, 6, 12, and 24 h. Patients with FLACC > 4 in post-anesthesia care unit (PACU) were given 1 mcg/kg fentanyl intravenous, repeated after 10 min if necessary. Patients with FLACC > 2 in the ward received 7 mg/kg oral ibuprofen. Opioid consumption at PACU and ibuprofen consumption at the ward were recorded. A 3-point Likert scale (1: poor, 2: fair, 3: good) was used to measure parental satisfaction at the 24th h. Data at the 24th h were obtained by calling the parents by phone. Other side effects were also recorded (block-related complications, local anesthetic toxicity, motor weakness, and vascular or abdominal organ puncture).

Sample size and statistical analysis

Conducting a pilot study, the required sample size was determined. The pilot study indicated that our primary outcome, mean FLACC score at the first post-operative hour, should be 2.20 ± 1.65 in the control ($n = 10$) and 0.95 ± 0.55 in the TFP block group ($n = 10$). Hence, in total, a sample size of 27 was calculated for the groups through G*Power version 3.1.9.2 (Heinrich Heine University Düsseldorf) with an effect size of 1.016, an α probability of 0.05, and a power of 0.95. Assuming possible dropouts, we decided to include 30 patients in each group.

Statistical Analysis was completed with the "SPSS 20.0 for Windows" (SPSS Inc., IL, ABD) program. The data were checked to fit into a normal distribution using the Kolmogorov-Smirnov test. Data that fit the normal distribution were evaluated with an independent sample t-test. Data that did not fit the normal distribution were evaluated using the Mann-Whitney-U test. Cate-

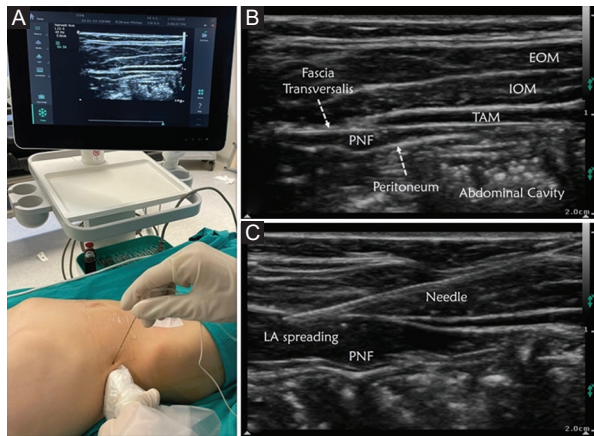

Figure 1. A: patient and ultrasound set-up for TFP block. B: sonographic landmarks. EOM: external oblique muscle; IOM: internal oblique muscle; TAM: transversus abdominis muscle; PNF: perinephric fat. C: transversalis fascia plane block after local anesthetic injection and needle trajectory.

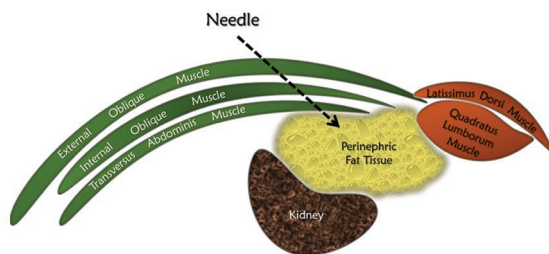

Figure 2. Basic illustration of transversalis fascia plane block.

gorical data were evaluated using the χ^2 or Fisher's exact tests. Values of $p < 0.05$ were significantly meaningful.

Results

A total of 75 patients were assessed for enrollment in this study, 11 of those did not meet the inclusion criteria while 4 of them did not agree to participate and were therefore excluded from the study. In the end, 60 patients were randomly allocated in two groups of 30 patients each. In Fig. 3, the CONSORT flow diagram of participants is demonstrated. There is no statistically significant difference between groups regarding demographic data, ASA classification, anesthesia duration, and operation time ($p > 0.05$) (Table 1).

FLACC scores in PACU at 1, 2, and 4, h were statistically lower in Group TFP. At 8, 12, and 24 h, there is no significant difference between the groups.

Opioid consumption in PACU was statistically higher in the control group than in the TFP group (12/30 vs. 3/30, respectively, $p = 0.015$). The rate of ibuprofen usage at the ward was higher in group control than in group TFP (11/30 vs. 2/30, respectively, $p = 0.010$) (Table 2).

There was no statistically significant difference between the groups regarding post-operative nausea and sedation scores. ($p = 0.671$ and $p = 0.518$ respectively). Parents' satisfaction at the end of 24 h was significantly superior in the TFP group ($p < 0.001$) (Table 3).

Discussion

According to the findings of the current study, performing a TFP block before surgical incision was associated with lower post-operative pain scores in the early post-operative period, less need for rescue opioid consumption, lower post-operative ibuprofen requirements, and higher parental satisfaction than the wound infiltration group.

During the surgical treatment, the surgeon chose not to open the inguinal canal and instead performed a high ligation technique. The incision was confined to the subcutaneous tissue and skin, and the suturing process involved closing the hernial sac, subcutaneous tissue, and skin in a nearly identical manner. It is important to note that all of these tissues are associated with the peripheral nerves of the abdominal wall, not the visceral pleura. While a transversus abdominis plane (TFP) block may not provide visceral analgesic effects, it does have analgesic activity for the structures of the abdominal wall.

Technical simplicity, selective unilateral blockage, lower risk of complications, and comparable or better analgesic outcomes are some of the advantages of interfascial plane blocks on the contrary of neuraxial anesthesia or nerve plexus blocks. Caudal anesthesia is a common neuraxial technique that can be used for perioperative analgesia during open hip surgeries and inguinal herniorrhaphy. However, there are possible complications such as intravascular or intrathecal injection, convulsions, hemorrhage in the retroperitoneal region, urine retention, or renal puncture.¹⁷ Moreover, it leads to a bilateral block that might be undesirable for unilateral hernia repair operations where TFPB would be a proper alternative. Caudal anesthesia is commonly employed for herniotomy to provide effective post-operative analgesia. Anesthesia providers often utilize

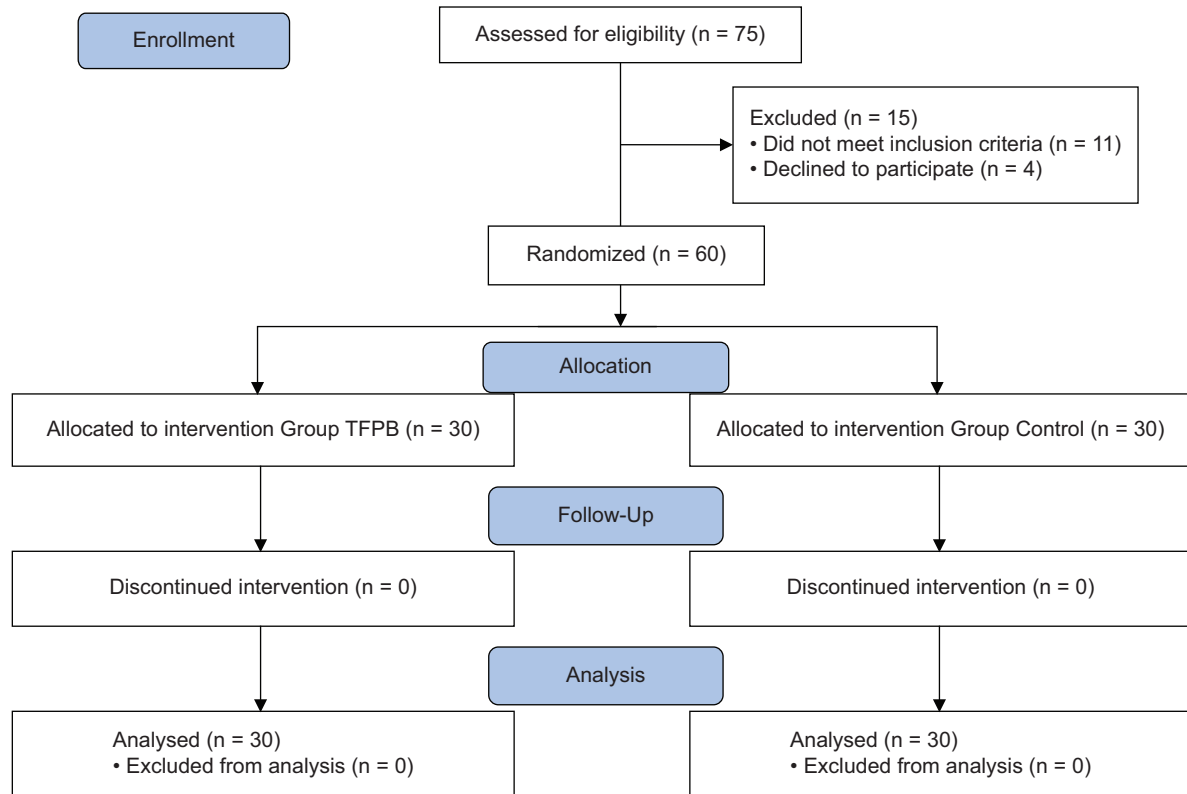

**Figure 3.** Consort flow diagram.**Table 1. Demographic data and comparison of operative procedures between groups**

Variables	Group TFP (n = 30)	Group control (n = 30)	p
Age (years)	4.25 (2.25-6)	5 (2.5-8)	0.583*
Weight (kg)	16.5 (11-23)	18.5 (11-24.5)	0.640*
Height (cm)	111 (97.5-127.5)	122.5 (95-140)	0.414*
Gender (f/m)	11/19	9/21	0.785**
ASA (I-II)	27/3	29/1	0.612**
Duration of anesthesia (min)	45 (40-50)	40 (32.5-45)	0.052*
Duration of surgery (min)	27.5 (20-30)	30 (20-30)	0.659*

*p > 0.05 Mann-Whitney U-test. **p > 0.05 Fisher's exact test. Values are expressed median (25-75%) or number, ASA: American Society of Anesthesiologist. Kg: kilogram; cm: centimeter; f: female; m: male; min: minutes.

landmark techniques for this purpose. It is important to note that caudal anesthesia affects both sides of the body. However, unintended complications such as intravascular or intrathecal injections, convulsions, or urine retention may arise. On the other

hand, the TFP (Transversus Abdominis Plane) block is performed under ultrasound guidance, enabling clear visualization of anatomical structures. This allows for simple and safe injection administration.

Before the advancement of ultrasonography guidance in regional anesthesia, the blind technique was used for TFP block as follows: 1 cm medial to the anterior superior iliac spine is defined as the suitable puncture side; the needle is advanced until a "pop" is felt as it passes through the external oblique muscle. However, this technique had a very unpredictable success rate¹⁸. Following the revolutionary introduction of point-of-care ultrasound guidance in regional anesthesia, the acquisition of this skill enabled practice with superior efficacy and safety as local anesthetics could be administered as close as possible to target nerves. A few studies have demonstrated ultrasound guided TFP block's efficacy in different procedures. According to the study by Aydın et al., TFP block is effective in lowering opioid consumption significantly at all-time intervals during the 24-h follow-up in women who underwent cesarean section under spinal anesthesia¹⁹.

Table 2. Comparison of the FLACC score assessment between groups

Variables	Group TFP (n = 30)	Group control (n = 30)	p
Flacc PACU	0 (0-1)	3 (2-5)	< 0.001*
Flacc 1 st	0 (0-0)	2 (1-3)	< 0.001*
Flacc 2 nd	0 (0-0)	1 (0-2)	0.001**
Flacc 4 th	0 (0-0)	0 (0-1)	0.03**
Flacc 8 th	0 (0-0)	0 (0-0)	0.429***
Flacc 12 th	0 (0-0)	0 (0-0)	NS
Flacc 24 th	0 (0-0)	0 (0-0)	NS
Opioid consumption (Y/N)	3/27	12/18	0.015****
Ibuprofen in ward (Y/N)	2/28	11/19	0.010****

*p < 0.001 Mann-Whitney U-test. **p < 0.05 Mann-Whitney-U test. ***p > 0.05 Mann-Whitney U-test. ****p < 0.05 Fisher's Exact test. Y: yes; N: no. Values are expressed median (25-75%) or number. PACU: post-anesthesia care unit.

Table 3. Comparison of the parent's satisfaction and side effects between groups

Variables	Group TFP (n = 30)	Group control (n = 30)	p
Parents satisfaction (f/g/e)	2/12/16	10/18/2	< 0.001*
Nausea (Y/N)	2/28	4/26	0.671**
Sedation (I/II/III)	23/6/1	19/9/2	0.518**

*p < 0.001 Fisher's exact test. **p > 0.05 Fisher's exact test. Values are expressed as a number. F: fair; g: good; e: excellent; Y: yes; N: no; I: awake and alert; II: quietly awake; III: asleep but easily roused.

In another study carried out in 2020 by AbdelBaser et al., 44 patients aged 12-60 months were included to evaluate the preemptive analgesic efficacy of TFP block. In correlation with the results obtained from this study, it demonstrated that TFP block application is associated with decreased post-operative analgesic consumption (paracetamol and fentanyl), lower post-operative pain scores recorded also with the FLACC scale, lower need for rescue analgesia, and enhanced parental satisfaction than the control group in pediatric patients as well⁸. The follow-up period was limited to 12 h in this study while we recorded pain scores for 24 h. This study compares an actual sham group with a TFP block. Unlike in this study, the control group of our study received wound infiltration rather than sham injection. Despite the fact

that the control group had low pain scores, the TFP block provided more effective analgesia in the early post-operative period.

Before performing TFPB, possible risks and complications must be studied and discussed. In order to avoid local anesthetic systemic toxicity, maximum doses of local anesthetics should not be exceeded, keeping in mind the physiological and pathological factors of each patient that may influence their metabolism, especially in pediatrics. Local anesthetics can be absorbed through the well-vascularized large surface areas of the fascial planes; and less cardiotoxic agents should be preferred ideally. In our study, bupivacaine was used as it is the only commercially available local anesthetic in Turkey that can be used for regional anesthesia. Lee et al. reported a case that demonstrated quadriceps femoris paralysis due to TFPB application after iliac bone grafting²⁰. Local anesthetics administered at the TFP potentially extend over the quadratus lumborum, passing through paravertebral spaces and eventually blocking the roots or branches of the lumbar plexus. In a cadaver study by Rosario et al., this compartment between the transverse abdominis muscle and transversalis fascia was demonstrated to be continuous with the fascia iliaca compartment²¹. In our study, we did not face any complications related to quadriceps paralysis; however, parents must be informed of the quadriceps weakness risk while consent is being obtained.

Another possible complication linked to abdominal wall blocks is the trauma of the adjacent structures and organs. In performing QLB, there is a possible risk of renal injury because the kidney lies anterior to the QL muscle, separated only by perinephric fat and fascia. As the perinephric fat is smaller in size in pediatric patients, there is a higher risk of injury when QLB is performed on children. Ahiskalioglu et al. reported a case of incidental hepatomegaly during QLB block in a pediatric patient in an effort to emphasize that anesthesiologists should keep in mind that solid organ damage must be avoided in plane block applications²². To minimize peritoneal penetration and liver or kidney trauma, the block area should be posterior enough so that the perinephric fat is underlying the transversalis fascia. Because the site of intervention for TFP block is more posterior than TAP, there is perinephric adipose tissue under the fascia instead of the peritoneum or liver. Hence, the TFP block is considered as a simple block to apply. On the other hand, the need to move the patient into both lateral positions after the surgery is a disadvantage of QLB block¹⁹. In this study, none of the patients had any damage to the peritoneum or adjacent

organs, and TFPB might be safer, and alternative to QLB for lower abdominal surgery.

In our institution, pediatric surgeons mostly perform open inguinal hernia repair, however, laparoscopy has been highly utilized throughout the world, as well. The advantages of laparoscopy include the ability to visualize contralateral defects, diminished post-operative pain, improved cosmesis, and lower complication rate. Potential disadvantages are proposed to be increased operation time, learning curves, higher incidence of PONV, and need of orotracheal intubation²³. In laparoscopy, the periton is penetrated and pneumoperitoneum is required. Therefore, TFP block would not provide adequate intraoperative or post-operative analgesia during a laparoscopic inguinal hernia repair. Hence, it must be noted that laparoscopic surgery might require a more challenging pain control and further techniques must be studied for laparoscopic scenarios where TFP is not adequate.

Genital branch of the GFN partially contributes to the innervation of the inguinal sac, II and IH nerve blocks do not cover this nerve branch which potentially leads to visceral pain due to traction on the hernial sac. Sasaoka et al. demonstrated that GFN block, when applied with II and IH nerve blockade, attenuated the hemodynamic stress response to surgical manipulation of the inguinal hernial sac, but did not have any post-operative analgesic effect²⁴. In the upcoming studies, TFPB accompanied by GFN block could also be compared with other analgesic techniques.

There are some limitations to the study. First, it was not possible to evaluate block success through dermatomal analysis as most children are unable to grasp the concept of paraesthesia, and even if they could, it would still not be possible as the patients were under general anesthesia when the block was being performed. In addition, we could not perform the block technique using the same volume saline solution to Group II patients. However, objectivity was key in this study; the same anesthesiologist performed the block each time, and another blinded anesthesiologist from our department's "Pain Crew" performed the post-operative follow-up.

Conclusion

Through this study, we suggest that ultrasound-guided TFP block provides lower post-operative pain scores in pediatric inguinal hernia repair; furthermore, it is a simple, safe and practical technique. Further studies are warranted to verify these findings and define the block's clinical characteristics better.

Funding

This project was supported by Atatürk University Scientific Research Project Coordinator. (TAB-2021-9143).

Conflicts of interest

The authors declare no conflicts of interest.

Ethical considerations

Protection of humans and animals. The authors declare that the procedures followed complied with the ethical standards of the responsible human experimentation committee and adhered to the World Medical Association and the Declaration of Helsinki. The procedures were approved by the institutional Ethics Committee.

Confidentiality, informed consent, and ethical approval. The authors have followed their institution's confidentiality protocols, obtained informed consent from patients, and received approval from the Ethics Committee. The SAGER guidelines were followed according to the nature of the study.

Declaration on the use of artificial intelligence. The authors declare that no generative artificial intelligence was used in the writing of this manuscript.

References

1. Johnson KN, Criss CN, Hirschl RB, Ladino-Torres M, Yang D, Jarboe MD. Ultrasound-guided pediatric inguinal hernia repair. *J Pediatr Surg.* 2021;56:1240-5.
2. Marte A, Caldamone AA, Aguiar LM. The history of the pediatric inguinal hernia repair. *J Pediatr Urol.* 2021;17:485-91.
3. Lau ST, Lee YH, Caty MG. Current management of hernias and hydroceles. *Semin Pediatr Surg.* 2007;16:50-7.
4. Cruz JR, Leal-Mérida G, Guadarrama-Díaz EO. Comparación de las características epidemiológicas, clínicas y quirúrgicas de pacientes con y sin recidiva de hernias inguinales operados en el Centro Médico Naval. *Cir Cir.* 2022;90:789-95.
5. Bowling K, Hart N, Cox P, Srinivas G. Management of paediatric hernia. *BMJ.* 2017;359:j4484.
6. Esposito C, Escolino M, Turrà F, Roberti A, Cerulo M, Farina A, et al. Current concepts in the management of inguinal hernia and hydrocele in pediatric patients in laparoscopic era. *Semin Pediatr Surg.* 2016;25:232-40.
7. Raveenthiran V, Agarwal P. Choice of repairing inguinal hernia in children: open versus laparoscopy. *Indian J Pediatr.* 2017;84:555-63.
8. Abdelbaser I, Mageed NA, El-Emam EM, Alseoudy MM, Elmorsy MM. Preemptive analgesic efficacy of ultrasound-guided transversalis fascia plane block in children undergoing inguinal herniorrhaphy: a randomized, double-blind, controlled study. *Korean J Anesthesiol* 2021;74:325-32.
9. Hebbard PD. Transversalis fascia plane block, a novel ultrasound-guided abdominal wall nerve block. *Can J Anaesth.* 2009;56:618-20.
10. Osorio W, Ceballos C, Moyano J. Effectiveness of acute post-operative pain management by the acute pain service. *Cir Cir.* 2022;90:197-201.
11. López-González JM, López-Álvarez S, Jiménez Gómez BM, Areán González I, Illodo Miramontes G, Padín Barreiro L. Ultrasound-guided transversalis fascia plane block versus anterior transversus abdominis plane block in outpatient inguinal hernia repair. *Rev Esp Anesthesiol Reanim.* 2016;63:498-504.

12. Black ND, Malhas L, Jin R, Bhatia A, Chan VW, Chin KJ. The analgesic efficacy of the transversalis fascia plane block in iliac crest bone graft harvesting: a randomized controlled trial. *Korean J Anesthesiol.* 2019;72:336-43.
13. Choudhary J, Mishra AK, Jadhav R. Transversalis fascia plane block for the treatment of chronic postherniorrhaphy inguinal pain: a case report. *A A Pract.* 2018;11:57-9.
14. Chilkoti GT, Gaur D, Saxena AK, Gupta A, Agarwal R, Jain S. Ultrasound-guided transversalis fascia plane block versus wound infiltration for both acute and chronic post-caesarean pain management - A randomised controlled trial. *Indian J Anaesth.* 2022;66:517-22.
15. Tulgar S, Serifsoy TE. Transversalis fascia plane block provides effective postoperative analgesia for cesarean section: new indication for known block. *J Clin Anesth.* 2018;48:13-4.
16. Ahiskalioglu A, Aydin ME, Doymus O, Yayik AM, Celik EC. Ultrasound guided transversalis fascia plane block for lower abdominal surgery: first pediatric report. *J Clin Anesth.* 2019;55:130-1.
17. Huang C, Zhang X, Dong C, Lian C, Li J, Yu L. Postoperative analgesic effects of the quadratus lumborum block III and transversalis fascia plane block in paediatric patients with developmental dysplasia of the hip undergoing open reduction surgeries: a double-blinded randomised controlled trial. *BMJ Open.* 2021;11:e038992.
18. Morrison K, Herbst K, Corbett S, Herndon CD. Pain management practice patterns for common pediatric urology procedures. *Urology.* 2014;83:206-10.
19. Aydin ME, Bedir Z, Yayik AM, Celik EC, Ates İ, Ahiskalioglu EO, et al. Subarachnoid block and ultrasound-guided transversalis fascia plane block for caesarean section: a randomised, double-blind, placebo-controlled trial. *Eur J Anaesthesiol.* 2020;37:765-72.
20. Lee S, Goetz T, Gharapetian A. Unanticipated motor weakness with ultrasound-guided transversalis fascia plane block. *A A Case Rep.* 2015;5:124-5.
21. Rosario DJ, Jacob S, Luntley J, Skinner PP, Raftery AT. Mechanism of femoral nerve palsy complicating percutaneous ilioinguinal field block. *Br J Anaesth.* 1997;78:314-6.
22. Ahiskalioglu A, Yayik AM, Aydin ME, Ahiskalioglu EO, Caglar O. Incidental hepatomegaly during quadratus lumborum block in pediatric patient. *J Clin Anesth.* 2019;54:112-3.
23. Esposito C, St Peter SD, Escolino M, Juang D, Settini A, Holcomb GW 3rd. Laparoscopic versus open inguinal hernia repair in pediatric patients: a systematic review. *J Laparoendosc Adv Surg Tech A.* 2014;24:811-8.
24. Sasaoka N, Kawaguchi M, Yoshitani K, Kato H, Suzuki A, Furuya H. Evaluation of genitofemoral nerve block, in addition to ilioinguinal and iliohypogastric nerve block, during inguinal hernia repair in children. *Br J Anaesth.* 2005;94:243-6.